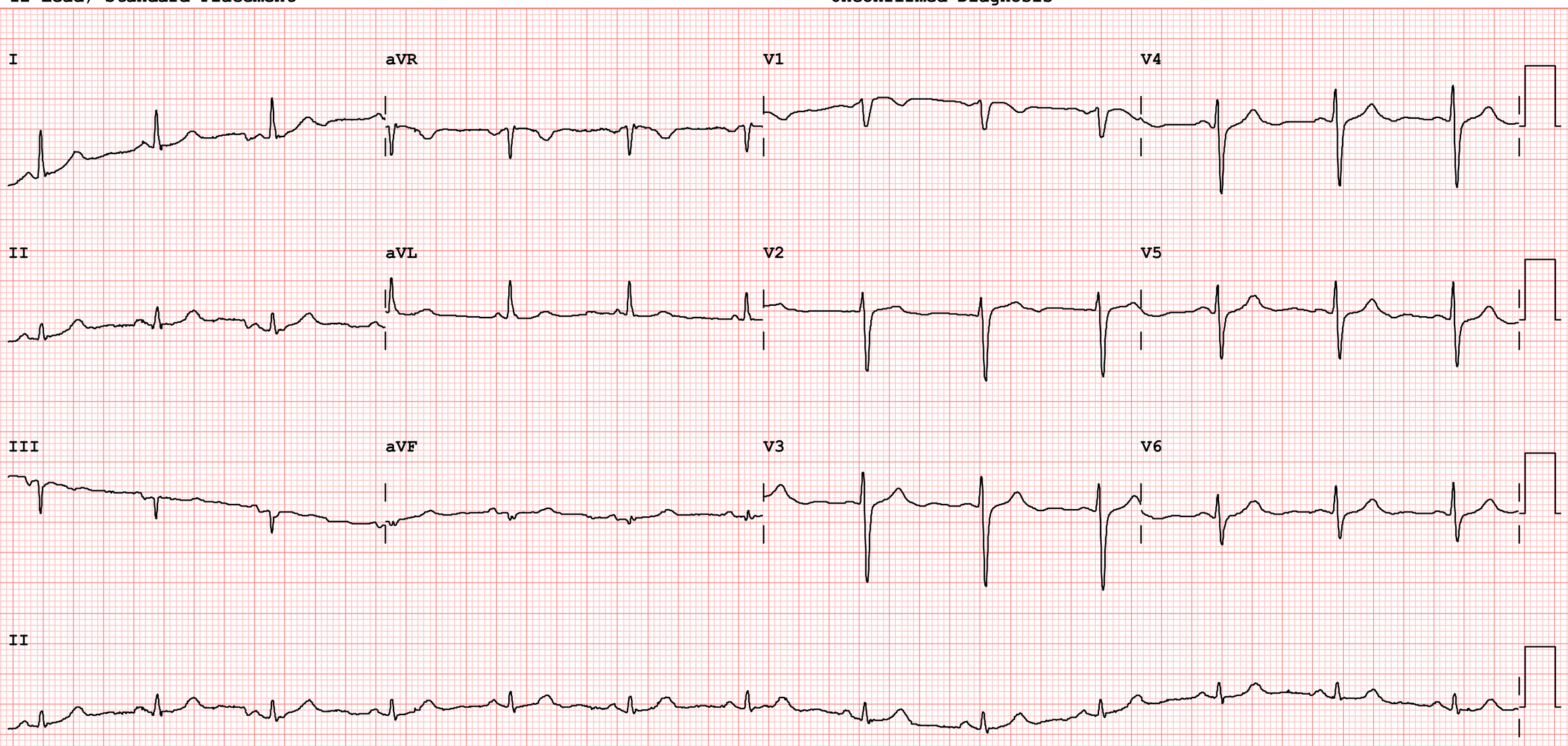
DR DHARMAVARAM VENUGOPALNAIDU 14/06/2024 11:44:48

75 Years Male SRINIVASA HEART CENTRE,HNK,WGL.

Rate	77	. SINUS RHYTHM.....normal P axis, V-rate 50- 99
RR	779	. LOW VOLTAGE, EXTREMITY LEADS.....all extremity leads <0.5mV
PR	123	. ABNORMAL R-WAVE PROGRESSION, LATE TRANSITION.....QRS area<0 in V5/V6
QRSD	92	. BASELINE WANDER IN LEAD(S) I,aVR,V1,V2,V3,V4,V5,V6
QT	384	
QTcB	435	
QTcF	417	
--AXIS--		
P	31	
QRS	-7	- OTHERWISE NORMAL ECG -
T	35	

12 Lead; Standard Placement Unconfirmed Diagnosis



Device: Speed: 25 mm/sec Limb: 10 mm/mV Chest: 10.0 mm/mV F 60~ 0.15-150 Hz 100B CL P?